## Physician - Peripheral Artery Diseases and Surgery/Percutan Interventions

## [MEP-47]

## Anterior Prosthetic Knee Dislocation with Popliteal Artery Injury: A Case Report

Ali Fuat Karaçuha<sup>1</sup>, Mehmet Cahit Sarıcaoğlu<sup>2</sup>, Evren Özçınar<sup>2</sup>, Levent Yazıcıoğlu<sup>2</sup>, Sadık Eryılmaz<sup>2</sup>

<sup>1</sup>Department of Cardiovascular Surgery, Trabzon Kanuni Training and Research Hospital, Trabzon, Türkiye <sup>2</sup>Department of Cardiovascular Surgery, Ankara University Faculty of Medicine, Ankara, Türkiye

Cardiovascular Surgery and Interventions 2024;11(Suppl 1):MEP-47

Doi: 10.5606/e-cvsi.2024.mep-47 E-mail: alifuatkaracuha@hotmail.com Received: September 14, 2024 - Accepted: September 29, 2024

Anterior dislocation is very rare in patients with a knee prosthesis. Few cases of acute vascular injury after anterior prosthesis dislocation have been reported in the literature with extremely poor outcomes. Herein, we reported the case of a 69-year-old female who developed an anterior knee prosthesis dislocation after a slip and fall at home, injuring the popliteal artery, which was spontaneously reduced. Following orthopedic controls, the patient was taken to the hybrid operating room, and digital subtraction angiography showed a transection of the right popliteal artery with no distal flow. Emergency fasciotomy and popliteal bypass were performed with simultaneous external fixation of the joint. Distal flow was restored and the limb was saved. External fixation of the knee allowed better stabilization of the joint, and preservation of the repaired vascular injury. Although there are no clear guidelines for management, we emphasize the importance of the hybrid operating room for rapid diagnosis of vascular trauma and rapid transition to open surgery to repair the injury.

Keywords: Injury, knee prosthesis, popliteal artery, trauma.

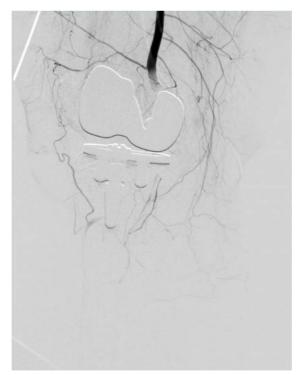

Figure 1. Digital subtraction angiography.

## References

- 1. Makaloski V, Stellmes A, Wyss D, Weiss S, Becker D, Wyss TR, et al. Posterior approach for revascularization in blunt popliteal vessel injury. Ann Vasc Surg 2018;48:89-96. doi: 10.1016/j.avsg.2017.10.019.
- 2. Frykberg ER. Popliteal vascular injuries. Surg Clin North Am 2002;82:67-89. doi: 10.1016/S0039-6109(03)00141-5.
- 3. Sillanpää PJ, Kannus P, Niemi ST, Rolf C, Felländer-Tsai L, Mattila VM. Incidence of knee dislocation and concomitant vascular injury requiring surgery: A nationwide study. J Trauma Acute Care Surg 2014;76:715-9. doi: 10.1097/TA.00000000000136.
- 4. Canovas F, Dagneaux L. Quality of life after total knee arthroplasty. Orthop Traumatol Surg Res 2018;104:S41-6. doi: 10.1016/j.otsr.2017.04.017.
- 5. Trickett JP, Scott RA, Tilney HS. Screening and management of asymptomatic popliteal aneurysms. J Med Screen 2002;9:92-3. doi: 10.1136/ jms.9.2.92.
- 6. Brown SL, Lewis M, Morrow DR. Endovascular repair of ruptured popliteal artery aneurysms: A case report and review of the literature. EJVES Short Rep 2016;32:24-8. doi: 10.1016/j.ejvssr.2016.07.001.
- 7. Chapman JA. Popliteal artery damage in closed injuries of the knee. J Bone Joint Surg Br 1985;67:420-3. doi: 10.1302/0301-620X.67B3.3997952.
- 8. Ahn RS, Brown MJ, Santilli MD. Traumatic anterior knee dislocation after total knee arthroplasty. Arthroplast Today 2015;2:97-9. doi: 10.1016/j. artd.2015.10.006.
- 9. Nicandri GT, Chamberlain AM, Wahl CJ. Practical management of knee dislocations: A selective angiography protocol to detect limbthreatening vascular injuries. Clin J Sport Med 2009;19:125-9. doi: 10.1097/JSM.0b013e31819cd37a.